Q2

npg

www.nature.com/iiir

A clinical study to assess the effectiveness of a hyaluronic-acid-based procedure for the treatment of premature ejaculation

A Littara^{1,2}, B Palmieri^{3,4}, V Rottigni^{3,4} and T lannitti⁵

Premature ejaculation (PE) is a sexual debilitating condition affecting many men worldwide and leading to important dysfunctions influencing the patients' affective and emotional life. Hyaluronic acid is a natural safe compound that has been widely used not only in the aesthetic medicine clinic but also for treatment of osteoarthritis. The present study proposes an experience with a hyaluronic-acid-based procedure for treatment of PE. Hundred-and-ten male patients underwent hyaluronic-acid injection in the glans penis to increase the volume and the circumference of their penis to prevent male PE and improve the patients' and their partners' sexual satisfaction. The intravaginal ejaculation latency time increased significantly from $88.34 \pm 3.14 \text{ s}$ to $293.14 \pm 8.16 \text{ s}$ 6 month after the procedure, remaining significantly higher, if compared with baseline values. Maximal glandular circumference increased from $98.51 \pm 0.71 \text{ mm}$ to $114.35 \pm 0.66 \text{ mm}$ after 6 months from the procedure. At 6-month follow-up, patients' self-rated satisfaction was 5.3 ± 0.07 (range: 4–6). At the follow-up, partners' self-rated satisfaction was 5.1 ± 0.09 (range: 3–6). The present clinical study showed that hyaluronic-acid injection for PE is a promising treatment for PE. The effect of the procedure in the long-term follow-up needs to be clarified.

International Journal of Impotence Research (2013) 0, 000-000. doi:10.1038/ijir.2013.13

Keywords: augmentation; filler; glans; penis

INTRODUCTION

Premature ejaculation (PE) is a common sexual debilitating dysfunction affecting 20–30% of all men worldwide.^{1,2} definition of PE has not been standardized yet³ because of the large and controversial debate surrounding this term. However, in medical practice, this term is commonly defined as 'the ejaculation that regularly occurs at or around initial vaginal penetration', and it is not the result of a prolonged absence from sexual activity. To achieve a precise diagnosis, the specialist often relies only on the patient's history without further laboratory or physiological tests.¹ PE pharmacological treatment includes the use of antidepressants, local anesthetic agents and phosphodiesterase type 5 inhibitors; currently, dapoxetine represents the only short-acting selective serotonin reuptake inhibitor licensed for PE treatment.¹ Filler materials have been extensively used for soft tissue augmentation in aesthetic surgery, but it is only recently that they have found an important application in the field of glans penis augmentation allowing to achieve a volume sufficient to prevent PE.^{2,6} Abdallah *et al.*² evaluated the effect of hyaluronic acid in 60 men affected by PE, demonstrating that intravaginal ejaculation latency time (IELT) increased 1 month after the injection of the compound in the penis. Furthermore, in 2008, another study⁶ reported positive results in a 5-year longterm study in which hyaluronic-acid gel was injected in 38 men. They demonstrated that IELT decreased if compared with 6-month follow-up, but it was still higher if compared with the pretreatment period. The patients and their partners reported high satisfaction for the procedure consisting in 76% and 63%, respectively.

Aim

The aim of this study was to investigate the effectiveness of hyaluronic-acid injection in glans penis to increase the volume and the circumference of the penis to prevent male PE and improve the patients' and their partners' sexual satisfaction. The rationale for this procedure is to increase the dermis thickness of the glans embedding the nervous fibres in highly cross-linked hyaluronic-acid atmosphere to reduce sensitivity of penile reflexes.

MATERIALS AND METHODS

Patients

A total of 171 male patients were screened between June 2009 and March 2011. Hundred-and-ten male patients aged between 25 and 42 years $(32.78 \pm 0.33 \text{ (mean} \pm \text{ s.e.m.)})$, affected by PE were included in this study. For the purposes of the present investigation, PE was defined as involuntary ejaculation during foreplay or within 1 min of penetration on at least 50% of occasions when attempting intercourse.⁷ Patients were selected at our clinic where the study was performed. Inclusion criteria were a stable, monogamous, heterosexual, relationship for at least 12 months. Exclusion criteria were a history of medication that can affect ejaculation 6 months before the beginning of the study, a history of drug abuse within 2 years before enrollment for the procedure, a history of or current major psychiatric disorder (psychiatric consultation was conducted at the time of enrollment), such as mood and anxiety disorders, schizophrenia, other psychotic disorders, alcoholism, erectile dysfunction and patients' or partners' decreased interest in sexual intercourse or other forms of sexual dysfunction. No other medication of psychotherapy was allowed during the study period.

¹Centro di Medicina Sessuale, Milan, Italy; ²Istituto di Laser-Chirurgia Sessuale, Milan, Italy; ³Department of General Surgery and Surgical Specialties, University of Modena and Reggio Emilia Medical school, Surgical Clinic, Modena, Italy; ⁴Poliambulatorio del Secondo Parere, Modena, Italy and ⁵Department of Physiology, School of Medicine, University of Kentucky Medical Center, Lexington, KY, USA. Correspondence: Dr T Iannitti, Department of Physiology, School of Medicine, University of Kentucky Medical Center, Lexington, KY, 40536-0298. USA.

 $\hbox{E-mail: } tommaso.iannitti@gmail.com\\$

Q3

Q4

Q5

Q6



Surgical procedure

The present study was performed according to the Helsinki declaration and local internal review board, and approval was obtained (it is available for viewing upon request from the Editor-in-Chief). All patients signed the informed consent. Each patient, comfortably sitting, was injected with a 28-G needle containing 1 ml of 1% lidocaine and prilocaine (Astra Pharmaceuticals, Milane, Italy) to induce local anesthesia. The circumference of the glans penis (deep connective tissue of the corpus spongiosum) was divided into three circles (from the base of the glans at a 1-cm distance from each other). The circles were then divided into quarter circles. An injection containing 1 ml hyaluronic acid (Variofill; Adoderm, GmbH) was injected into every quarter with a 27-G needle for a total of 12 injections performed in a single session (Figure 1). The patients' and partners' satisfaction was rated on the basis of a scale 1–10 (1 =dissatisfied; 10 = satisfied). IELT, a subjective measure defined as the time between the start of vaginal intromission and the start of intravaginal ejaculation, was evaluated for each couple. Evaluations about the increase of glans circumference and patients' and partners' satisfaction were also performed. Following the procedure, the patients did not receive any further aesthetic treatment.

Assessment of patients' and partners' satisfaction was done. Patients and partners were asked to self-rate their control and satisfaction with sexual intercourse before and after the procedure, using a scale from 1 to 6 (1 = not satisfied; 6 = very satisfied). This information was collected by an allied health-care professional and kept in our clinic database.

Statistical analysis

Statistical analysis was performed using Minitab (v15.1; UK). A paired t-test was used. A value of P < 0.05 was considered significant. Data are reported as mean + s.e.m.

RESULTS

At baseline, patients' self-rated satisfaction was 1.2 ± 0.04 (mean \pm s.e.m.; range: 1–2). Partners' self-rated satisfaction was 1.3 ± 0.05 (mean \pm s.e.m.; range: 1–3). Treatment was well tolerated. No dropout or uncompleted procedure was reported. No pain was observed when performing local anesthesia. No inflammatory signs or other adverse reactions were observed in all cases. The IELT increased significantly from 88.34 ± 3.14 s

(mean \pm s.e.m.) to 293.14 \pm 8.16 s (mean \pm s.e.m.) after 6 months from the procedure (P<0.001; Figure 2a). Maximal glandular circumference, measured by tapeline, increased from

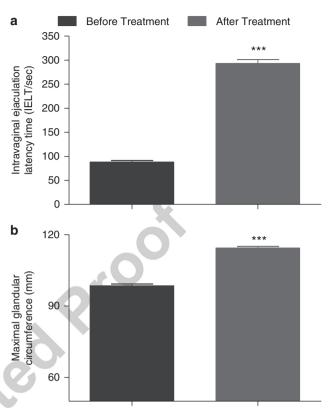

Figure 2. (a). IELT (second) and (b) maximal glandular circumference (mm) before and after surgical procedure. Data are presented as group mean \pm s.e.m. ****P<0.001.

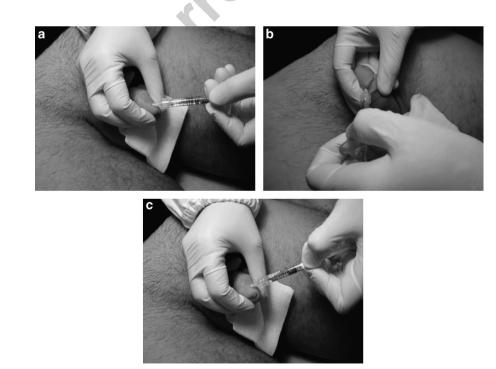

Figure 1. (a-c) The circumference of the glans penis is virtually subdivided into three circles (starting from the base of the glans at a distance of 1 cm from each other). Then, each circumference is further subdivided into quarter circles where 1 ml of hyaluronic acid is injected.

Q7

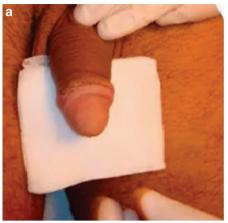

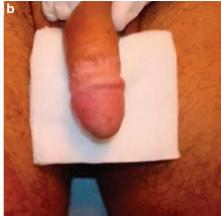

Figure 3. Clinical situation (a) before and (b) after hyaluronic-acid injection in the glans penis.

 98.51 ± 0.71 mm (mean \pm s.e.m.), as measured before treatment, to 114.35 ± 0.66 mm (mean \pm s.e.m.) at 6 months (P < 0.001; Figure 2b; Figure 3). At 6-month follow-up, patients' self-rated satisfaction was 5.3 ± 0.07 (range: 4–6). At the follow-up, partners' self-rated satisfaction was 5.1 ± 0.09 (range: 3–6).

DISCUSSION

The present study shows that hyaluronic-acid injection can be effectively used for treatment of PE, allowing to achieve a significant increase in IELT. At 6-month follow-up, IELT was still significantly higher, if compared with baseline values. The maximal glandular circumference increased from 98.5 mm to 114.3 mm at 6-month follow-up. Self-rated patients' and partners' sexual satisfaction was rated as 5 or 6 by 90 and 74 subjects, respectively, at 6-month follow-up. According to the present study, the procedure is well tolerated without adverse reactions. This is the first article describing this procedure and well confirms the favorable outcome previously reported in an experimental study in dogs⁸ where hyaluronic acid was injected into the glans penis and its effectiveness was assessed by histological evaluation 6 months after the procedure. Histological analysis showed the presence of cavities with materials, suggesting that, after 6 months, hyaluronic acid can still be found in the lamina propria of the glans penis. Another study, performed in men by the same research group,^{9,10} also supports the use of hyaluronic acid as a safe and effective treatment of PE, inducing a significant peniscircumference augmentation. This is the first time that hyaluronic acid is used for treatment of PE and appears promising, strongly suggesting further studies in this field. The present clinical study presents a limitation that is the absence of a long-term follow-up. Hyaluronic acid has been widely used in aesthetic surgery, and complications are very rare and promptly manageable by expert surgeons. Therefore, it is possible that such a procedure, based on the protocol we are proposing, may be integrated in the aesthetic clinic and performed on a routine basis.

CONFLICT OF INTEREST

The authors declare no conflict of interest.

ACKNOWLEDGEMENTS

This work was not supported by grants. Written informed consent was obtained from the patients for publication of the data and images included in this manuscript. A copy of the written consent is available for review by the Editor-in-Chief of this journal.

AUTHOR'S CONTRIBUTION

The authors contributed equally to this work. The authors hereby certify that all work contained in this review is original. The authors claim full responsibility for the contents of the article.

REFERENCES

- 1 Mohee A, Eardley I. Medical therapy for premature ejaculation. *Ther Adv Urol* 2011; **3:** 211–222.
- 2 Abdallah H, Abdelnasser T, Hosny H, Selim O, Al-Ahwany A, Shamloul R. Treatment of premature ejaculation by glans penis augmentation using hyaluronic acid gel: a pilot study. *Andrologia* 2011; 44(Suppl 1): 650–653.
- 3 Sadeghi-Nejad H, Watson R. Premature ejaculation: current medical treatment and new directions (CME). *J Sex Med* 2008; **5**: 1037–1050; quiz 1051-2.
- 4 Marmor J. Impotence and Ejaculatory Disturbances. Sexual Experience. MD: TheWilliams & Wilkins Co: Baltimore, pp 407–410, 1976.
- 5 The World Health Organisation (WHO) (International Classification of Diseases-ICD, 1994) (WHO, 1994).
- 6 Kwak TI, Jin MH, Kim JJ, Moon DG. Long-term effects of glans penis augmentation using injectable hyaluronic acid gel for premature ejaculation. *Int J Impot Res* 2008; **20**: 425–428.
- 7 Kim SW, Paick JS. Short-term analysis of the effects of as needed use of sertraline at 5 PM for the treatment of premature ejaculation. *Urology* 1999; **54**: 544–547.
- 8 Moon DG, Kwak Tl, Cho HY, Bae JH, Park HS, Kim JJ. Augmentation of glans penis using injectable hyaluronic acid gel. *Int J Impot Res* 2003; **15**: 456–460.
- 9 Kim JJ, Kwak TI, Jeon BG, Cheon J, Moon DG. Human glans penis augmentation using injectable hyaluronic acid gel. *Int J Impot Res* 2003; **15**: 439–443
- 10 Kim JJ, Kwak TI, Jeon BG, Cheon J, Moon DG. Effects of glans penis augmentation using hyaluronic acid gel for premature ejaculation. Int J Impot Res 2004; 16: 547–551.

This work is licensed under a Creative Commons Attribution 3.0 Unported License. To view a copy of this license, visit http://creativecommons.org/licenses/by/3.0/